JK SCIENCE

ORIGINAL ARTICLE

Treatment of Comminuted Long Bone Fractures by Biological Plating

Tahir Afzal, Nitih Sharma, Anil Gupta

Abstract

The concept of biological osteosynthesis refers to the conservation of vascularity of the bone during surgical intervention to ensure the continued vitality of the individual fragments and to achieve improved fracture healing. Main principle of biological fixation by minimally invasive locked plate osteosynthesis (MILPO) in long bone fractures is relative stability which is provided by using long plate with limited number of screws. Some biomechanical studies have been reported about this issue. However, clinical studies are still missing. The aims of this prospective study were to evaluate the clinical and radiological results of adult tibia fractures treated by MILPO. A prospective study was conducted with in a period of one and a half year; from Jan. 2015 to May 2016 on 60 patients who presented to emergency wing of orthopaedic depttOf govt. medical college and hospital, Jammu during this period. In our series of 60 patients most of the patients were in the age group of 25-40 years, average age was 35.7 years. RTA accidents accounted for 50% of cases in our series. : Most of the patients had a follow up ranging from 6-15 months.Patients were assessed as per the criterion laid down by S.J Lam at each follow up Most of the patients(70%) had radiological union between 16-25 weeks. Out of 30 patients, 4 patients of fracture humerus were not assessed in this group.2 pateints with deep wound infection and infected non union did not ambulate and is still under treatment for infection and non union. MIPO technique provides good bone healing and decreases incidence of nonunion and need for bone grafting. The technique of biological plating can be used in fractures where locked nailing cannot be done like vertical slit and markedly comminuted fractures.

Key Words

Minimally invasive Osteosynthesis, Biological Locked plate, Screw

Introduction

Biological fixation by minimally invasive locked plate osteosynthesis (MILPO) has become an option for treating of long bone fractures. It has well-documented

biological advantages compared to conventional plate osteosynthesis including reduced tissue devitalization, avoidance of iatrogenic damage of blood supply around the fracture and early fracture union with decreased wound complications.(1-19). The basic principles of this technique include indirect closed reduction, extraperiosteal dissection, anatomic alignment and relative stability which permits limited motion at the fracture site and creates secondary bone healing with callus formation (7)

Materials & Methods

A prospective study was conducted with in a period of one and a half year; from Jan. 2015 to May 2016 on 60 patients who presented to emergency wing of orthopaedic depttOf govt. medical college and hospital, Jammu during this period. In our series of 60 patients

From the Department of Orthopedics, Govt. Medical College, Jammu- J&K India Correspondence to : Dr. Tahir Afzal lecturer, Department of Orthopedics, Govt. Medical College, Jammu- J&K India



most of the patients were in the age group of 25-40 years, average age was 35.7 years.

Fractures included :-fractures with longer defects, fractures with comminution with number of viable fragments filling the gap.

Fractures excluded:- simple spiral, oblique or tranverse fractures where standard interfragmental compression

Table.1 Age wise distriburion of study population

Age in Years	No. of patients	Percentage
20-25	4	7
26-30	20	33
31-35	10	17
35-40	12	20
41-45	8	13
46-50	2	3
50 and above	4	7
Total	60	100

Table.3 Associated Injuries/Diseases

Nescitchju/deze 32	
# kgfac 4	
#24 and 2	
East 2	
HNCED 2	
Laurackap 2	
Legingto 2	
Frantum# 2	
Netofurans 2	
Exic# 2	
Bapaciis 2	
Sliveljuvek 2	
Ak # 2	

Table.4 Full Weight Bearing in Months

must be used.

The Strain Theory of Parren:- In the case of short oblique or tranverse fractures, all forces (bending, shear and rotation) are concentrated to the single fracture site, causing considerable deformation. In more complex and comminuted fractures, the same external forces are distributed over a much longer distance, resulting in only

Table.2 Localisation of Fractures

Site	No of pa t ents	Percentage
Femur Diaphyiis	22	37%
Subtrochanteric Fractures	12	20%
Supracondylar Femur Fractures	16	26%
Tibia Fractures	6	10%
Humerui Fractures Total	4 60	7% 100%

Table.5 Bone Grafting

Primary	6	10%
Secondary	2	3%
No Bone	52	87%
Graft		

Table.6. Limb Leangth

Limb Length	No of Patients	Percentage
No LLD	44	73%
Shortening 1 cm	12	20%
Shortening 2 cm	4	7%
Shortening >2 cm	0	0
Total	60	100%

Months	No of patents	Percentage
0-2	0	0
2-4	36	64.28%
>4-6	16	28.57%
>6-8	2	3.57%
Total	54	96.42%

minimal deformation at a specific fracture line.so callus once formed is not repeatedly disturbed. So comminuted fractures are healed rapidly when their vascularity is preserved. All patients were treated by the same surgical team in the first author's institution. The patients on admission after taking care of ABC of trauma



Fig.1-6 Showing operative and postoperative Pictuers of Procedure

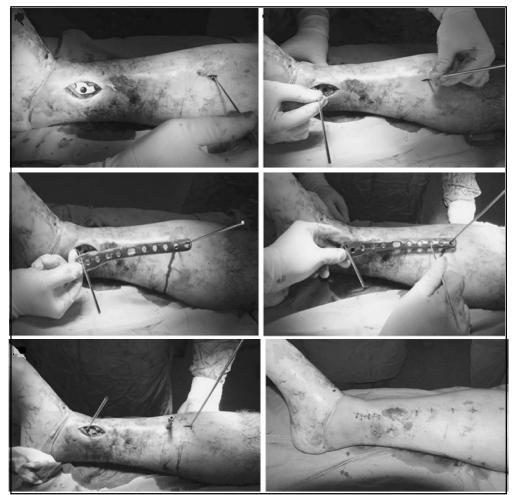

Table.7. Complications

Complications	No of Patients
Superficial Wound	8
Infection	
Deep Wound Infection	4
DVŤ	2
Implant Failure & Non	2
Union	
Delayed Union	2
Mortality	0

Table.9. Final Results

Range of Motion	No of Patients	Percentage
ROM 80-100%, No Pain	42	70%
ROM 60-80% Mild Pain	14	23.3%

management were examined carefully but in a steadfast manner to rule out any head, neck, chest, abdominal and pelvic Injuries. This was followed by primary treatment

Table.8. Implants

No of Patents
18
26
4
10
2

in the form of splintage to the affected limb(s) or Skin/ skeletal traction,Analgesics,I.V Fluids,Antibiotics and prophylactic immunisation for tetanus. Routine investigations were done.Operative procedures were

carried out at the earliest when patients were fit for Anesthesia.Implants used were properly selected .

Tibia being a superficial bone and could be reached



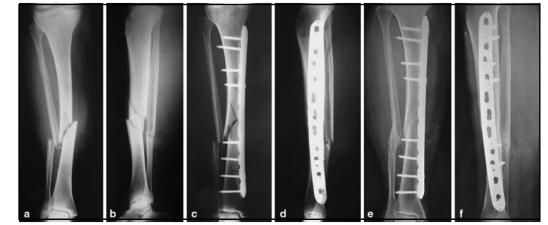

Fig.7-12 Showing X Ray Pictuers operative and postoperative Pictuers of Procedure

easily through an anteromedial approach without any damaging important structure. For Femur, posterolateral or lateral approach were used which provided access to femoral shaft and trochanter respectively. Forhumerus posterior approach was used. If Tourniquet was used as in case of tibial fractures, it was released and hemostasis achieved. Thorough wound irrigation was done and wounds closed in layers with a suction drain in place.Patients were put on broad spectrum antibiotics for the shortest possible period depending upon wound condition.Post operativeSkiagrams both AP and Lateral views were taken for permanent record. Active static exercises and movements of adjacent joints were started the next day.Sutures removed between 10th -14th post op day.Follow up of the patients was done at 4 weekly intervals until union occurred.Patients were assessed clinically as well as radiologically.Range of motion of adjacent joints and any

other complications if present were noted. Patients were made ambulatory with non weight bearing crutch walking as soon as the pain was tolerable.Patients were discharged as soon as the stitches were removed with the advice of non weight bearing ambulation and were followed up every 4 weeks in the OPD Controlled(guarded) weight bearing was allowed gradually over a period of time and full weight bearing allowed after confirming both clinically as well as radiologically the evidenc of union.

Results

The varioui fact that emerged during the course of this study were ai follows: In our series of 60 patenti most of the patenti were in the age group of 25-40 year, average age was 35.7 years. RTA accidenti accounted for 50% of caiei in our Series.

Follow Up: Most of the patents had a follow up ranging from 6-15 monthi.Patents were assessed as per the criterion laid down by S.J Lam et al follow up (Excellent:ROM 80-100%,No pain ; Good:ROM 60-80%,Mild pain; Moderate: ROM 30-60%, Moderate pain; Poor: ROM<30%, severe pain)

Out of 30 patenti, 4 patents of fracture humerus were not assessed in thii group.2 pateinti with deep wound infecton and infected non union did not ambulate and sitll under treatment for infecton and non union.

Radiological Union in Weeks: Moit of the patents (70%) had radiological union between 16-25 weeks **Discussion**

The technique of biological plating can be used in fractures where locked nailing cannot be done like vertical slit and markedly comminuted fractures. There is rapid fracture consolidation due preserved vascularity. There is fewer incidences of delayed union and non union. There



is decreased need for bone grafting. There is less incidence of exposure due to limited exposure and less chances of refracture. There is no chance of vascular complication by carefully inserting the plate submuscularly through limited incisions. The method is less time consuming and cost effective. The usefulness of Biological Plating has been established in the present study. Hence, the procedure can be used safely in "Comminuted fractures of long bones " with proper indications.

References

- Baumgaertel F, Parren SM. Treatment of ex perimental comminuted subtrochantric femur fractures in sheep. J Trauma 1993; 7(2): 160-62
- Baumgaertel F, Gotzen L.Biological plate fixation of comminuted fractures of femur. *Unfallchirurg* 1994;97: 78-84
- 3. Bruce D. Pitfalls error and complications in the use of locking kuntscher nails. *Clin Orthop* 1986; 212
- Chrisovitsinos John P. Bridge plate osteosynthesis of 20 comminuted fractures of femur. *Acta Ortho Scand* 1997; : 68:72-76
- 5. David LH, Paul YS, David L, Joseph B, Jr. Minimally invasive plate osteosynthesis of distil fractures of tibia. *Injury* 1997; 28: SA42-SA48
- 6. Farouk O, Krettek C, Miclau T, Schandelmaier P, Guy P, Tscherne H. Minimally invasive plate osteosynthesis and vascularity: preliminary results of a cadaver injection study.

Injury 2005; 28(Suppl 1):7–12

- Gautier E, Sommer C. Guidelines for the clinical application of the LCP. *Injury* 2003; 34(Suppl 2):63–76
- 8. Gerner A,Ganz R. A biological approach to the treatment of complex fracture of proximal tibia ; Combined internal and external osteosynthesis.*Injury* 1998;29 (3):8.

- Krettek C, Schandelmaier-P, Tscherne-H. Distil femoral fractures. Transarticular reconstruction, percutaneous plate osteosynthesis and retrograde nailing. *Unfallchirug* 1996; 99(1): 2-10.
- Krettek C, Schandelmaier-P, Tscherne-H.Distil femoral fractures: Minimally invasive percutaneous plate osteosynthesis using DCS in proximal and distil femoral fractures. *Injury* 1997;,28: S-A-20- S-A-30
- 11. Gunaki RB, Sharma HD. Study of comminuted fracture shaft of femur in adults. *IJO* 2000;34: 1
- 12. Strauss EJ, Schwarzkopf R, Kummer F, Egol KA. The current status of locked plating: the good, the bad and the ugly. *J Orthop Trauma* 2008; 22:479–86
- 13. Schatzker J, Tile M. The rationale of operative fracture care . Springer- Verlag , Berlin, 1996.
- Fafouk O, Krettek C, Miclau T, *et al.* Effects of percutane ous and conventional plating techniques on the blood supply of femur. *Arch Orthopedics Trauma Surgry* 1998; 117: 438-41
- 15. Ostrum RF, Geel C.Indirect reduction and internal fixation of supracondylar femur fractures without bone grafting.

J Orthop Trauma 1995; 9: 278-84.

- 16. Ruedi TP, Sommer C, Leutenegger A. New technique in indirect reduction of long bone fractures. *Clinical Ortho Related Research* 1998; 347: 27-34.
- 17. Varshneya AK, Srivastava A, Gupta UN. Interlocking plate for treatment of diaphyseal fractures of tibia - preliminary report of 25 patients. *IJO* 1999; 33(4):99.
- Wenda K, Runkel M, Degreif J, Rudig L. Minimally invasive plate fixation in femoral fractures. *Injury* 1997; 28, Suppl, no. 1, S-A-13-S-A-19
- Terry Canale S, Beat JH. Campbell's Operative orthopaedics, 12th edition., 2015